## Strataderm®

scar therapy gel



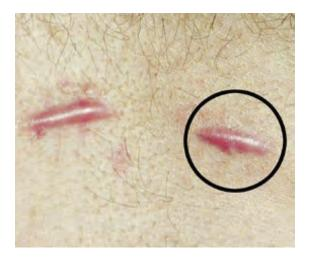

Before treatment



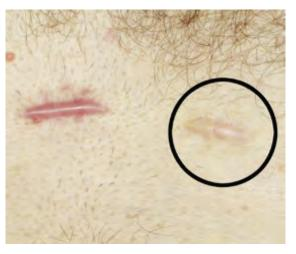

After 2 months treatment Left scar remained untreated Right scar treated for 2 months

Linear hypertrophic scar after nevis extraction Age of scars before treatment: 14 months Monotherapy treatment with Strataderm



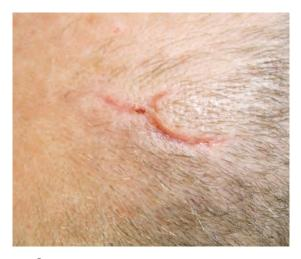

Before treatment



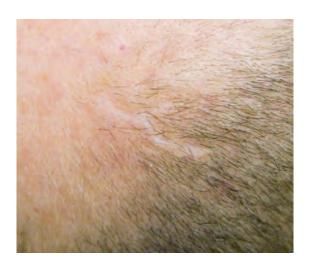

After 90 days

Linear hypertrophic scar after trauma on the scalp 2 week old scar Monotherapy treatment with Strataderm



Manufactured by:

Stratpharma AG, Aeschenvorstadt 57, CH-4051 Basel, Switzerland Represented in the USA by: